Fig. 1



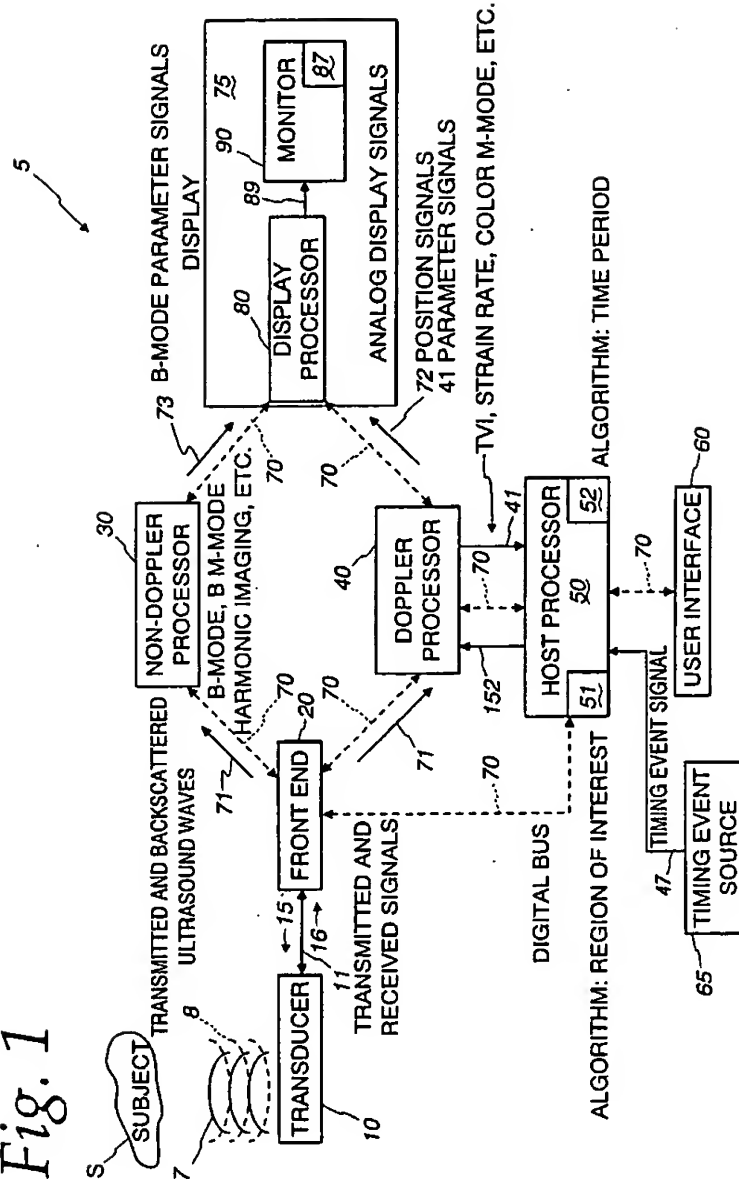

2/6

Fig. 2

MYOCARDIUM TISSUE
STRUCTURE 105



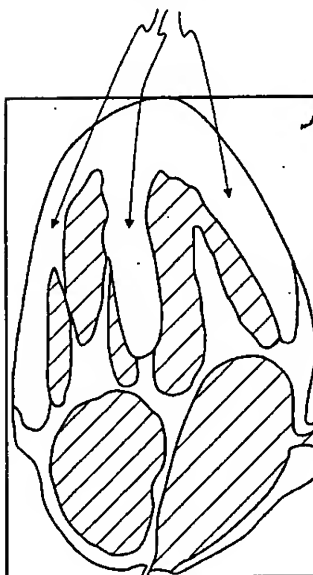

APICAL 4-CHAMBER
VIEW OF HEART

10064085-061002

10064085 061002

+

Fig. 3

3/6

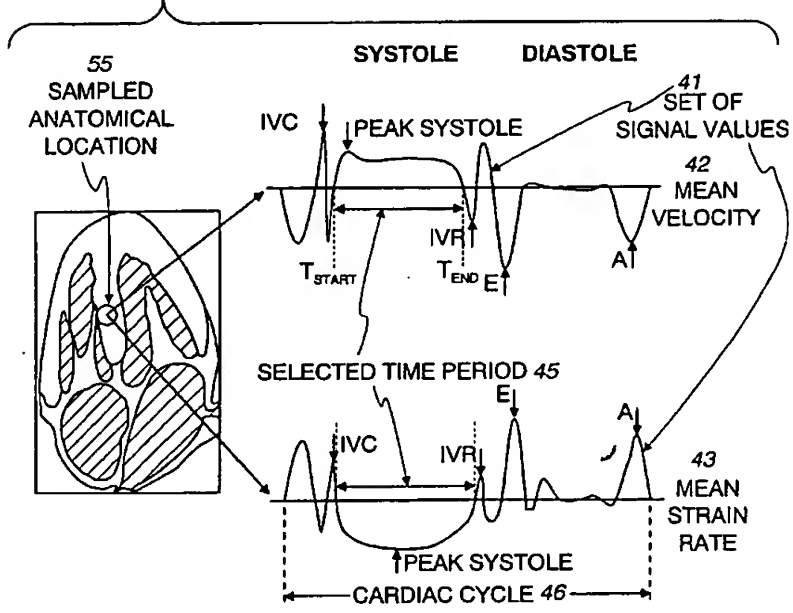

Fig. 4



+

Fig. 5

4/6



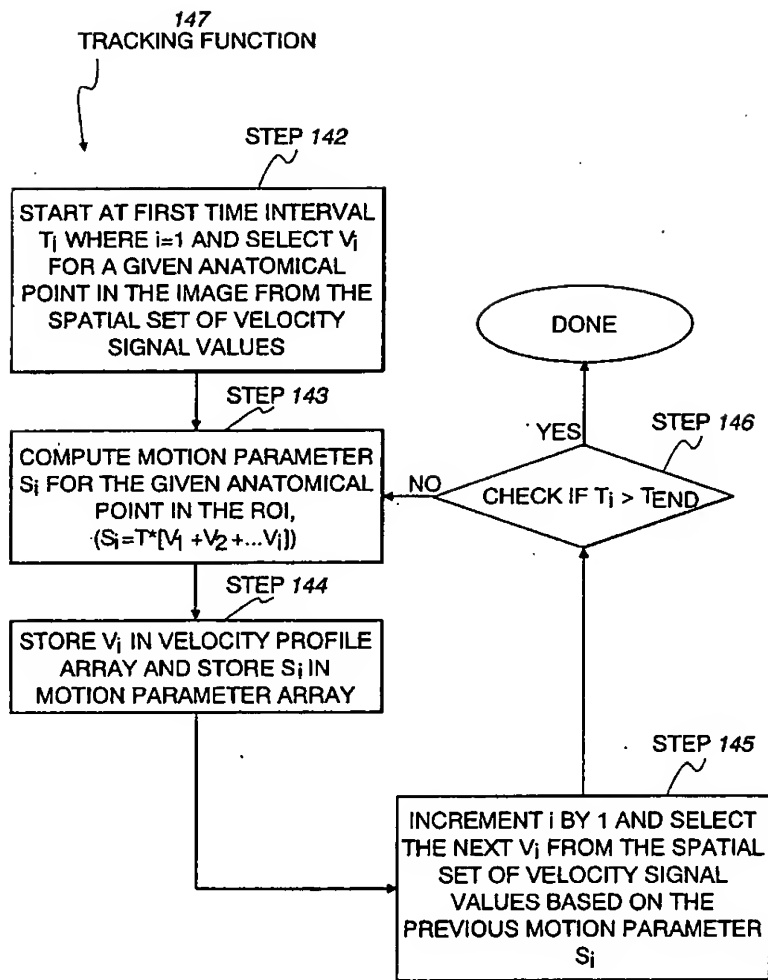

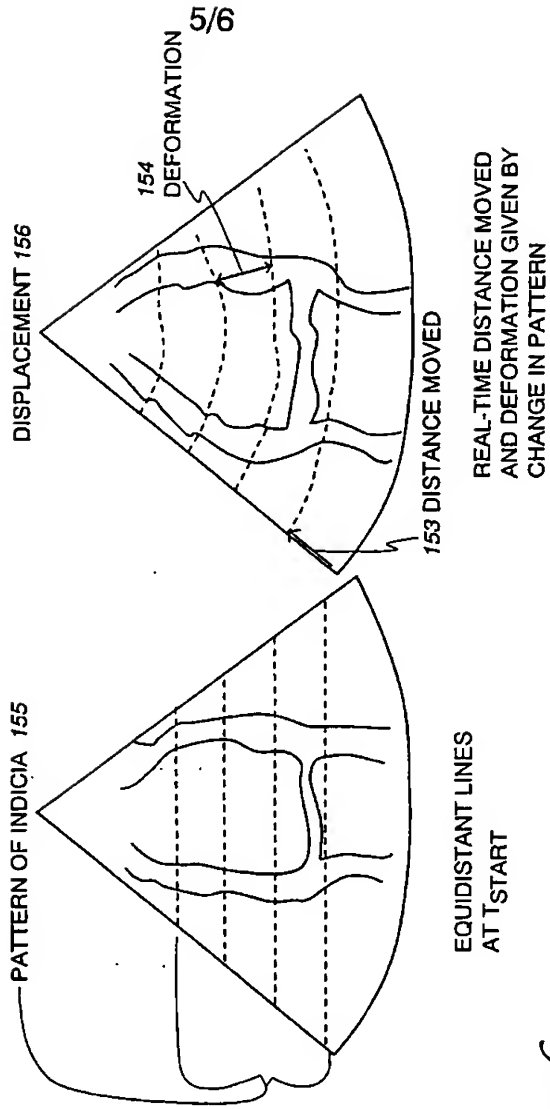

Fig. 6

Fig. 7

